S no.	OPD No.	Name Age/sex	Diagnosis	Radiographic Findings	Treatment plan
1.	95273	Shashi kr 23/M	Recession wrt 32		Lateral Pedicle Graft for the recession coverage wrt 32 PRE OPERATIVE  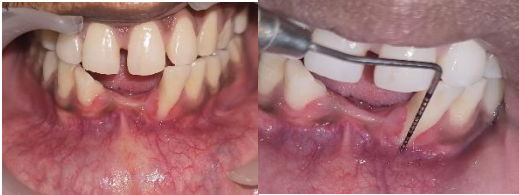 During Surgery  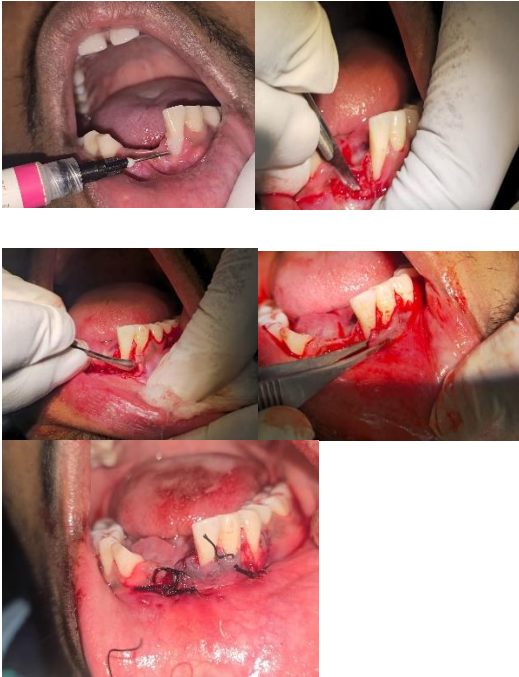 Post operative after 7 days 

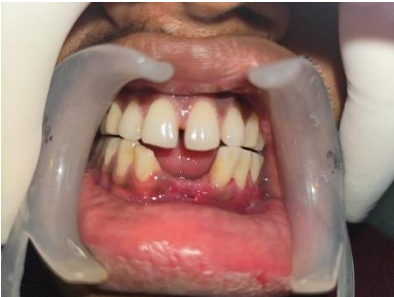

2.	12122	Raj kr 35/M	Recession wrt13		Pinhole Surgical technique and placement of chorion membrane for recession coverage wrt 13 Pre operative      
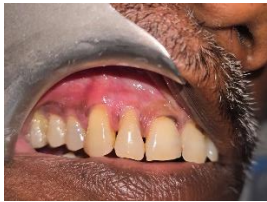

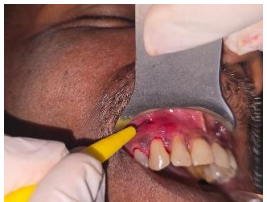

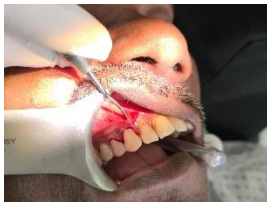

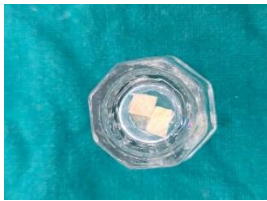

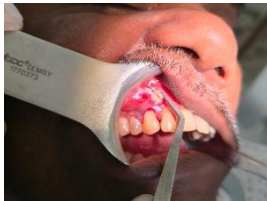

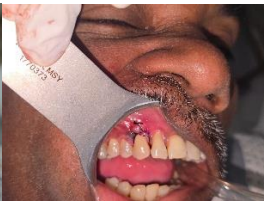

----	-------	----------------	-----------------	--	---

3.	22178	Kajal kumari 25/F	Unrestorable teeth wrt 36		Socket Preservation using Ice cream cone technique wrt 36 Pre operative  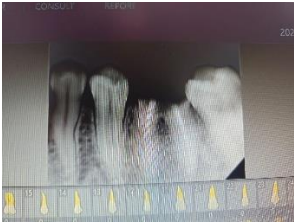 During Procedure        
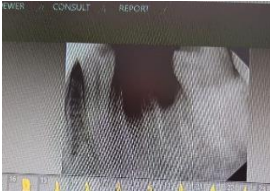

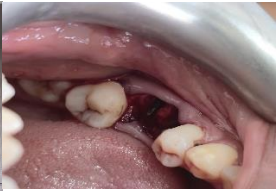

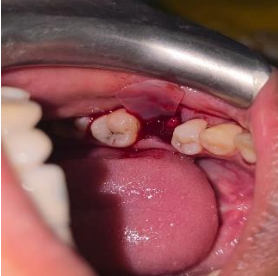

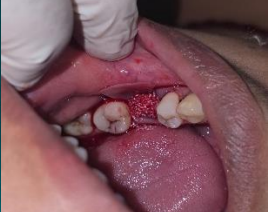

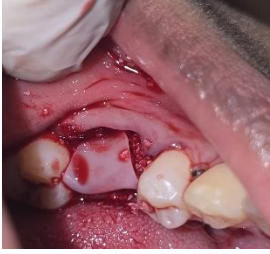

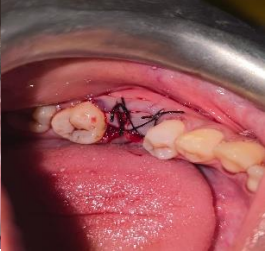

----	-------	----------------------	------------------------------	--	---

